Vol. 31 No. 3, May 2024 596-602 DOI:10.4308/hjb.31.3.596-602 ISSN: 1978-3019

EISSN: 2086-4094

Effect of Toxoplasma Infection Dosage on IgG, IgM, Fetus Weight and Body Length, and Necrosis of Placenta and Fetal Heart

Hafi Nurinasari^{1,5}, Sajidan^{2*}, Bambang Purwanto^{1,3}, Dono Indarto^{1,4}, Didik T Subekti^{6,7}

¹Doctorate Program of Medical Sciences, Faculty of Medicine, Universitas Sebelas Maret, Surakarta 57126, Indonesia

ARTICLE INFO

Article history:
Received October 13, 2023
Received in revised form November 18, 2023
Accepted December 29, 2023

KEYWORDS:
Toxoplasma,
necrosis of placenta and fetal heart,
lg G,
lg M,
fetus weight,
body length

ABSTRACT

One of the most prevalent zoonotic illnesses in the world, toxoplasmosis, affects both humans and animals and is caused by the parasite Toxoplasma gondii. The infection will trigger the immune system to increase antibody production. This study aims to determine the dose of toxoplasma that causes necrosis in rats placental and fetal hearts. This study was laboratory experimental research with a Randomized Control Trial (RCT). The study design used a post-test only with a control group design. The Ig G variable obtained from the control group (CG) and treatment group 3 (TG3) is the most significant because the mean value difference was the largest (176.56). The Ig M variable obtained from the control group with treatment group 3 (TG3) is the most significant because the mean value difference is the largest (33.47). The fetus weight variable obtained from the control group with treatment group 3 (TG3) is the most significant because the mean value difference is the largest (2.6). The body length variable obtained from the control group between treatment group 3 (TG3) is the most significant because the mean value difference is the largest (1.26). There was a significant difference in placental tissue necrosis (p = 0.034) and heart (p = 0.025) between the control group (CG) and treatment group 3 (TG3). Therefore, there was a significant difference in Ig G, Ig M, fetus weight, body length, placental tissue necrosis, and fetal heart at the 103 dose compared to the 102, 101, and normal

1. Introduction

The parasite that causes toxoplasmosis, one of the most prevalent zoonotic illnesses that can affect both people and animals, is *Toxoplasma gondii*. (Abbas *et al.* 2019). There are large regional and national differences in the prevalence of toxoplasma infection. Certain regions—North America, Southeast Asia, Northern Europe, and the African Sahel countrieshave low seroprevalence (10–30%).

Latin America and Africa's tropical nations have significant incidence, but Central and Southern European nations have moderate prevalence.

* Corresponding Author

E-mail Address: Sajidan fkip@staff.uns.ac.id

(Robert-Gangneux and Dardé 2012). Infection with Toxoplasma is present in over 60% of certain populations in different parts of the world (Atthias *et al.* 2020). Because the oocyst survives better in hot, humid climates and lower altitudes, toxoplasmosis infection is frequently highest in certain regions of the world (Khan *et al.* 2017).

The toxoplasmosis parasite typically infects humans when they consume tissue cysts found in raw or undercooked meat or water tainted with oocysts. (Thai *et al.* 2019). There are two ways in which toxoplasmosis can spread: horizontally through the intake of raw vegetables, tainted milk, and undercooked meat, and vertically through the placenta from mother to fetus (Retmanasari *et al.* 2017).

²Biology Study Program, Faculty of Education, Universitas Sebelas Maret, Surakarta 57126, Indonesia

³Department of Internal Medicine, Faculty of Medicine, Universitas Sebelas Maret, Surakarta 57126, Indonesia

⁴Department of Physiology and Biomedical Laboratory, Faculty of Medicine, Universitas Sebelas Maret, Surakarta 57126, Indonesia

⁵Department of Obstetric and Gynecology, Faculty of Medicine, Universitas Sebelas Maret, Surakarta 57126, Indonesia

⁶The Center of Veterinary Research (BBALITVET), Bogor 16124, Indonesia

⁷Biomedical Research Center, National Research and Innovation Center (BRIN), Bogor 16124, Indonesia

Toxoplasma gondii can infect in several ways; if infection happens in early pregnancy, it can cause congenital abnormalities, fetal death, abortion, stillbirth, or premature birth (McAuley 2014; Chen et al. 2017). With increasing gestational age, the rate of transmission from mother to child rises, beginning at 15% at 13 weeks gestation, 44% at 26 weeks gestation, and 71% at 36 weeks gestation (Thiébaut et al. 2007; Kieffer and Wallon 2013; Curcio et al. 2020). T. gondii infection will induce increased antibody production. Examination of antibodies to immunoglobulin G and immunoglobulin M (IgG, IgM) can be used to establish the diagnosis. Finding toxoplasma-specific IgG and IgM antibodies is necessary for the diagnosis of acute toxoplasmosis infection (Simaniuntak et al. 2019). An infection with T. gondii can cause oxidative stress, which can limit trophoblast invasion, decrease angiogenesis, cause endothelial dysfunction, and result in acute atherosclerosis (Jarvie et al. 2010; Dincel and Atmaca 2016).

2. Materials and Methods

A Randomized Control Trial is employed in this experimental laboratory investigation (RCT). The sole study design that was used was a post-test with a control group. Eight-week-old female Rattus novergicus rats weighing 200-250 grams were used in this investigation. First, for a week, all of the chosen rats were housed in the University Center Food and Nutrition's animal laboratory at Gadjah Mada University in Yogyakarta after being carefully adapted from a reliable breeder. Rats with bright eyes, fur, active movement, and a voracious appetite were provided with standard BR II food through water freely (at libitum), all in a uniform cage environment. Rats that were ill, pregnant, or that passed away throughout the course of treatment were excluded. The Center for Veterinary Research Bogor provided the T. gondii isolates that were used with the RH strain. The Faculty of Medicine, Universitas Sebelas Maret, has concluded in letter No. 56/UN27.06.6.1/ KEP/EC/2021 that this study is ethically suitable and viable.

In this study, female rats that had gone through the pregnancy process were divided into four groups: one control group which was not given toxoplasma isolate, and the other three groups were given different doses of toxoplasma isolate, which are 10¹, 10², and 10³ tachyzoites. Doses of toxoplasma with 10⁴ had high levels of inflammation. Each group consisted of four pregnant rats. Toxoplasma isolate was administered intraperitoneally with a volume of 2 ml on the 12th day of pregnancy (Dubey *et al.* 1997). Then, the IgG and IgM levels were measured through rat blood samples on the 16th day of gestation. On the same day, pregnancy termination was carried out, followed by measurement of fetal body weight and length, as well as sampling of placental tissue and heart tissue.

Placental and cardiac tissue samples were then processed for histopathological preparation. Hematoxylin-Eosin staining was used to make histopathological preparations at Sebelas Maret University's Laboratory of Anatomical Pathology. The percentage of tissue necrosis in placental and cardiac tissue was assessed based on microscopic observations of histopathological preparations using four times magnification in five randomized visual fields.

The One-way ANOVA test was used for statistical analysis on data with homogeneous variance and a normal distribution. Data that were not normally distributed or not homogeneously varied were analyzed by the Kruskal-Wallis test. Data with significant differences for each treatment were then further tested with the Tukey test with a 95% confidence degree (α = 0.05). Data that did not differ significantly were not tested further with multiple comparison tests. Data analysis was done using SPSS 18 software for Windows.

3. Results

The subjects in this study were sixteen female rats that went through pregnancy and induction with toxoplasma isolates on the 12th day of gestation. In this study, the subjects were split up into four groups, each of which received the same number of samples. Different from the control group, each group was given toxoplasma induction with different doses. Random selection was used to assign the rats to each group.

The variables IgG, IgM, fetal body weight, and length in each group had a P value >0.05 based on the normality test, indicating that the study's data was normally distributed.

Based on Table 1 ANOVA test on the IgG control group (CG) variable, the mean value of 16.08±0.71, treatment group 1 (TG1) was 104.91±2.72, treatment

598 Nurinasari H et al.

group 2 (TG2) was 182.42±1.44 and Treatment 3 (TG3) was 192.64±3.99 with p-value = 0.000 <0.05, which means that there was a significant difference between the four Ig G treatments.

In the control group (CG) IgM variable, the mean value was 1.99 ± 10.00 , treatment group 1 (TG1) was 17.91 ± 0.33 , treatment group 2 (TG2) was 29.16 ± 1.48 and treatment group 3 (TG3) was 35.46 ± 0.37 with p-value = 0.000 <0.05 which means there is a significant difference between the four Ig M treatments.

Based on Table 2 of the control group (CG) fetal body weight variables, the mean value of 4.78 ± 0.43 treatment group 1 (TG1) was 2.34 ± 0.70 , treatment group 2 (TG2) was 2.20 ± 0.09 and treatment group 3 (TG3) of 2.18 ± 0.08 with a value of p = 0.000 < 0.05 which means there is a significant difference between the four fetal body weights treatments.

In the control group (CG) fetal body lengths variable, the mean value was 3.70 ± 0.32 , treatment group 1 (TG1) was 2.55 ± 0.20 , treatment group 2 (TG2) was 2.45 ± 0.04 and treatment group 3 (TG3) of 2.43 ± 0.05 with p value = 0.000 < 0.05 which means that there is a significant difference between the four fetal body lengths treatments.

Based on Table 3 which shows a post hoc test of the IgG variable, the strongest significance difference was found between control group (CG) with treatment group 3 (TG3) as it had the largest Mean Difference value (176,563) compared to the control group (CG) with treatment group 1 (88,835) and the treatment group 2 (166.348).

Next, data from post hoc test of the IgM variable, the strongest significance difference was found between control group (CG) and group 3 (TG3) as it had the largest Mean Difference value (33.470) compared to the control group with treatment group 1 (15.920) and treatment group 2 (27.168).

Post hoc test of the fetal body weights variable, the strongest significance difference was found between the control group with treatment group 3 (TG3) as it had the largest Mean Difference value (2,600) compared to the control group with treatment group 1 (2,448) and treatment group 2 (2,580).

Post hoc test of the fetal body lengths variable, the strongest significance difference was found between the control group with treatment group 3 because it had the largest Mean Difference value (1,268) compared to the control group with treatment group 1 (1,155) and treatment group 2 (1,253).

The data in Table 4 shows a significant difference in placental tissue necrosis (p = 0.034) and heart tissue necrosis (p = 0.025) between the control group (CG) and treatment group 3 (TG3).

On histopathological observation of normal placenta and not induced by toxoplasma isolate, normal placental tissue was found with necrotic focus of less than 5% (Figure 1A). In the histopathological observation of the placenta induced by toxoplasma at a dose of 10¹, the placental tissue was found to be normal with less than 20% necrotic focus (Figure 1B). On the histopathological observation of the placenta induced by toxoplasma at a dose of 10², normal placental tissue was found with necrotic focus of less than 50% (Figure 1C). On the histopathological observation of the placenta induced by toxoplasma at a dose of 10³, normal placental tissue was found with necrotic focus of less than 75% and the placenta appeared atrophic (Figure 1D).

On histopathological observation of a normal fetal heart and not induced by toxoplasma isolates, the heart with normal ventricular walls was observed (Figure 2A). While in fetal heart tissue induced by toxoplasma at a dose of 10¹, the atrial wall (a) appeared slightly widened and thinned while the ventricular wall (v) was relatively normal (Figure 2B). In the heart tissue induced by toxoplasma at a dose of 10², the atrial wall

Table 1. Results of one way ANOVA test on rat IgG and IgM levels after toxoplasma induction

		Mean±SD				
	CG	TG1	TG2	TG3	P value	
Ig G (ng/ml)	16.08±0.71	104.91±2.72	182.42±1.44	192.64±3.99	<0.001**	
IgM (ng/ml)	1.99±10.00	17.91±0.33	29.16±1.48	35.46±0.37	<0.001**	

^{*}signifikan pada α < 0.05, **signifikan pada α < 0.001

Table 2. Results of one way ANOVA test on fetal body weight and length

		Mean±SD			
	CG	TG1	TG2	TG3	P value
Fetal body weights (gram)	4.78±0.43	2.34±0.70	2.20±0.09	2.18±0.08	<0.001**
Fetal body lengths (cm)	3.70±0.32	2.55±0.20	2.45±0.04	2.43±0.05	<0.001**

Table 3. Results of tukey post-hoc analysis on rats IgG and IgM levels after toxoplasma induction and fetal body weig	ht
and length	

Dependen variable	Group		Mean difference	Sig.	95% confidence interval	
					Lower bound	Upper bound
IgG (ng/ml)	CG	TG1	88.835*	0.000	92,756	84,914
		TG2	16.348*	0.000	170,269	162,426
		TG3	176.563*	0.000	180,484	172,641
	TG1	TG2	77.513*	0.000	81,434	73,591
		TG3	87.728*	0.000	91,649	83,806
	TG2	TG3	10.215*	0.000	14,136	6,294
IgM (ng/ml)	CG	TG1	15.920*	0.000	17,121	14,719
		TG2	27.168*	0.000	28,369	25,966
		TG3	33.470*	0.000	34,671	32,269
	TG1	TG2	11.248*	0.000	12,449	10,046
		TG3	17.550*	0.000	18,751	16,349
	TG2	TG3	6.303*	0.000	7,504	5,101
Fetal body weights	CG	TG1	2.448*	0.000	2,097	2,798
(gram)		TG2	2.580*	0.000	2,230	2,930
		TG3	2.600*	0.000	2,250	2,950
	TG1	TG2	0.133	0.426	0.218	0.483
		TG3	0.153	0.362	0.198	0.503
	TG2	TG1	0.133	0.426	0.483	0.218
		TG3	0.020	0.903	0.330	0.370
Fetal body lengths (cm)	CG	TG1	1.155*	0.000	0.863	1.447
		TG2	1.253*	0.000	0.960	1.545
		TG3	1.268*	0.000	0.975	1.560
	TG1	TG2	0.098	0.481	0.195	0.390
		TG3	0.113	0.418	0.180	0.405
-	TG2	TG3	0.015	0.913	0.277	0.307

Table 4. Results of kruskal-wallis analysis on rats placenta and heart necrosis

	Me	ean±SD	Dyralus
	CG	TG3	P value
Placenta	31.25±22.5	68.75±12.5	0.034*
<u>Heart</u>	1.25±2.5	32.5±21.79	0.025*

(a) appeared dilated and necrotic while the ventricular wall (v) was relatively normal (Figure 2C). In the cardiac tissue induced by toxoplasma at a dose of 10³, the atrial wall (a) appeared dilated and necrotic, while the ventricular wall (v) was thickened and appeared atrophic (Figure 2D).

4. Discussion

In determining the diagnosis of toxoplasmosis, there are several tests that can be carried out including serological tests, histological examination and isolation of *T. gondii* (Yuliawati and Nasronudin 2015). IgM can develop right away after being infected with *T. gondii* and go away in a few months, but IgG can occur in the initial one to two weeks of infection and last for years

or even life. The serological tests and the methodology utilized determine the sensitivity and specificity of the tests. A study conducted and compared 6 test studies using the IgM ELISA showed that the sensitivity was between 93-100% and specificity was 99.1% 77.5 (Yuliawati and Nasronudin 2015). The combination of IgG and IgM ELISA tests is most often used (Halonen and Weiss 2013). Infectious disorders in humans and animals, including toxoplasmosis, are commonly diagnosed using the well-known serological diagnostic technique known as ELISA (Enzyme Linked Immunosorbent Assay) (Subekti and Kusumaningtyas 2011).

Rats are more resistant than mice to *T. gondii* although infection depends on the strain of the animal, individual immunity, method of infection, and the stage and strain of *T. gondii* infected (Hartati *et al.* 2007). These rodents also have short maturity and high adaptation from the biological and morphological levels to survive on land and water (Khademvatan *et al.* 2017).

Filisetti and Candolfi (2004) found that in the humoral immune response. The first component of

Nurinasari H et al.

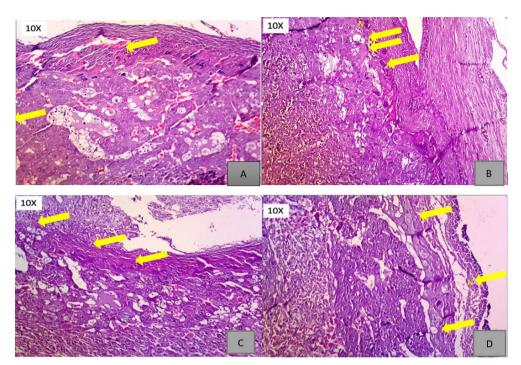

Figure 1. Histopathological preparations of placental tissue necrosis with 4x microscope magnification: (A) control group placental tissue (without toxoplasma induction), (B) placental tissue group 1 (toxoplasma induction dose of 10¹), (C) placental tissue group 2 (toxoplasma induction dose of 10²), (D) placental tissue group 3 (toxoplasma induction dose of 10³) (yellow arrows indicate areas of necrosis)

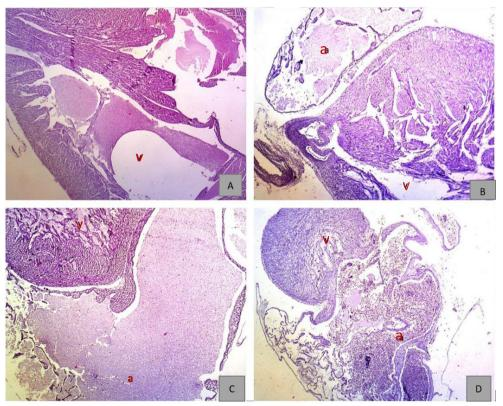

Figure 2. Histopathological observations of fetal heart tissue necrosis with 4x microscope magnification: (A) control group heart tissue (without toxoplasma induction), (B) heart tissue group 1 (toxoplasma induction dose of 10¹ tachyzoites), (C) cardiac tissue group 2 (Toxoplasma induction dose of 10² tachyzoites), (D) group 3 heart tissue (Toxoplasma induction dose of 10³ tachyzoites) (a: atrium, v: ventricle)

an antibody to develop in a toxoplasma infection is IgM, which is seen in the peritoneal fluid two days after infection. While in serum, When the first week of infection is over, IgM can be detected. This goes accordingly with the findings in this study, which on the examination of rat serum on the 7th day after injection of toxoplasma isolate in rats, it was found that there was a significant increase in IgM levels (p<0.001). The highest rate of congenital infection in rat fetuses was found in rats inoculated with 10,000 strains of toxoplasma oocysts on the 12th day of gestation (Dubey *et al.* 1997).

This study revealed that treatment group 3 (TG3) had significantly greater body weight and length than the control group (CG). According to Hurt *et al.* 2022, When compared to toxoplasma-negative women, toxoplasmosis exhibits a statistically significant correlation with a lower birth weight and premature birth rate. The odds of preterm delivery and low birth weight were found to be 1.7 and 1.9 times higher, respectively.

Histopathological analysis revealed macrophage infiltration in necrosis areas in the Central Nervous System (CNS), lungs, liver, heart, and muscles. Toxoplasmosis can cause pathological changes in a variety of organs, including the brain, neurons, microglia, liver parenchyma, heart, skeletal muscle, fetal membranes, and leukocytes (Rina *et al.* 2021). The multinucleated placental syncytiotrophoblast, which makes up the placenta's outer layer and comes into direct contact with maternal blood during two stages of attachment and intracellular replication, is infected by *T. gondii* infection (Ander *et al.* 2018).

When *T. gondii* infection affects the heart, the main complication is myocarditis, which is characterized by an influx of inflammatory cells and either myocyte necrosis or not. Cardiac tissue damage depends on the intensity of the inflammatory response and *T. gondii* tachyzoites in myocytes (Zhou *et al.* 2021).

Placental tissue's necrosis was found in several previous studies associated with *T. gondii* infection. In a sheep model that underwent abortion in the acute phase (abortion on days 7 to 14) after toxoplasma infection, thrombosis and infarct necrosis of the placental tissue was found. This was caused by vascular damage to the placental tissue. However, the cause of vascular damage in sheep placental tissue that causes thrombosis and necrosis of infarction is not known with certainty (Castano *et al.* 2014). Several hypotheses concerning the pathophysiology have been proposed, such as the idea that a *T. gondii* infection causes the

mother's body temperature to rise (Owen *et al.* 1998) and an increase in IFN- γ secretion, which then induces trophoblasts to secrete fibrinogen-like protein 2 (fgl2), which is a prothrombotic factor (Castano *et al.* 2014).

Increased IFN- γ due to *T. gondii* infection was found in sheep (D Verhelst *et al.* 2015) and rats (Ikeda Rina *et al.* 2021). This is consistent with this study's results, which showed a significant difference (p = 0.034) in the percentage of necrosis area in the placental tissue of rats induced by toxoplasma isolates compared to the control group.

In conclusion, there was a significant difference in Ig G, Ig M, fetus weight, body length, placental tissue necrosis, and fetal heart at the 10³ dose compared to the 10², 10¹, and normal doses.

Acknowledgements

The authors would like to acknowledge to the Ministries of Education, Culture, Research and Technology, Inter University Center Food and Nutrition Gadjah Mada University Yogyakarta, The Center of Veterinary Research Bogor and Laboratory of Anatomical Pathology, Sebelas Maret University Surakarta for the financial support and help to this research.

References

Abbas, I.E., Villena, I., Dubey, J.P. A., 2019. Review on toxoplasmosis in humans and animals from Egypt. *Parasitology.* 147, 1–81. https://doi.org/10.1017/S0031182019001367

Ander, S., Ruzki, E., Erora, N., Sadovsky, Y., Coyne, C., Boyle, J., 2018. Human placental synsitiotrofoblast restrict *Toxoplasma gondii* attachment and replication and respon to infection by producing immunomodulary chemokines. *American Society for Microbiology.* 9, e01678-17.

Attias, M., Teixeira, D.E., Benchimol, M., Vommaro, R.C., Crepaldi, P.H., De Souza, W., 2020. The life-cycle of *Toxoplasma gondii* reviewed using animations. *Parasites and vectors*. 13, 588. https://doi.org/10.1186/s13071-020-04445-z

Castaño, P., Fuertes, M., Ferre, I., Fernández, M., Ferreras, M.D.C., Moreno-Gonzalo, J., González-Lanza, C., Katzer, F., Regidor-Cerrillo, J., Ortega-Mora, L.M., Pérez, V., Benavides, J., 2014. Placental thrombosis in acute phase abortions during experimental *Toxoplasma gondii* infection in sheep. *Veterinary Research.* 45, 9. Chen, X.Q., Zhou, C.X., Elsheikha, H.M., He Shuai., Hu G.X., Zhu,

Chen, X.Q., Zhou, C.X., Elsheikha, H.M., He Shuai., Hu G.X., Zhu, X.Q., 2017. Profiling of the perturbed metabolomic state of mouse spleen during acute and chronic toxoplasmosis. *Parasites Vectors*. 10, 339. https://doi.org/10.1186/s13071-017-2282-6

Curcio, A.M., Shekhawat, P., Reynolds, A.S., Thakur, K.T., 2020. Neurologic infections during pregnancy. *Handb Clin Neurol.* 172, 79-104. https://doi.org/10.1016/B978-0-444-64240-0.00005-2 602 Nurinasari H et al.

Dincel, G.C., Atmaca, H.T., 2016. Role of oxidative stress in the pathophysiology of *Toxoplasma gondii* infection. *Journal of Comparative Pathology*. 154, 74. https://doi.

org/10.1016/j.jcpa.2015.10.039 Dubey, J.P., Shen, S.K., Kwok, O.C., Thulliez, P., 1997. Toxoplasmosis in rats (Rattus norvegicus): congenital transmission to first and second generation offspring and isolation of *Toxoplasma gondii* from seronegative rats. *Parasitology*. 115, 9-14. https://doi.org/10.1017/ s0031182097008950

D. Verhelst, S. De Craeye, M. Jennes, P. Dorny, B. Goddeeris, E. Cox, 2015. Interferon-gamma expression and infectivity of Toxoplasma infected tissues in experimentally infected sheep in comparison with pigs. *Veterinary Parasitology*. 207, 7-16. https://doi.org/10.1016/j. Parasitology. 207, vetpar.2014.11.014

Filisetti, D., Candolfi, E., 2004. Immune response to *Toxoplasma gondii*. *Ann Ist Super Sanita*. 40, 71–80. Halonen, S.K., Weiss, L., 2013. Toxoplasmosis. *Han Clin Neurol*.

114, 125-145.

Hartati, S., Raharjo, S., Widiyono, I., 2007. Studi gambaran histopatologis hepar, pulmo, lien dan otak serta uji serologis pada tikus (Rattus norvegicus) yang diinfeksi Toxoplasma gondii. Jurnal Sain Veteriner. 35,9-15. http://doi.org/10.22146/jsv.29283

Hurt, K., Kodym, P., Stejskal, D., Zikan, M., Mojhova, M., Rakovic, J., 2022. Toxoplasmosis impact on prematurity and low birth weight. *PLoS ONE*. 17, e0262593. https://doi.org/10.1371/journal.pone.0262593

Ikeda Rina, Ushio Nanako, Abdou Ahmed M, Furuoka Hidefumi, Mishikawa Yoshifumi, 2021. Toll-like receptor 2 is involved in abnormal pregnancy in mice infected with *Toxoplasma gondii* during pregnancy. Frontiers in Microbiology. 12, 1-14. https://doi.org/10.3389/fmicb.2021.741104

Jarvie, E., Hauguel-de-Mouzon, S., Nelson, S.M., Sattar, N., Catalano, P.M., Freeman, D.J., 2010. Lipotoxicity in obese pregnancy and its potential role in adverse pregnancy

outcome and obesity in the off spring. Clin Sci (Lond). 119, 123–129. https://doi.org/10.1042/CS20090640 Khademvatan, S., Forrutan, M., Hazrati, K.k., Dalvand, Sahar, K., Massoumifard, S., Hedayati, R.F., 2017. Toxoplasmosis in rodents: a systematic review and meta-analysis in

Iran. Journal of Infection and Public Health. 10, 487-493. Khan, M.U., Rashid, I., Akbar, H., Islam, S., Riaz, F., Nabi, H., Ashraf, K., Singla, L.D., 2017. Seroprevalence of Toxoplasma gondii in South Asian countries. Rev Sci Tech. 36, 981-996. https://doi.org/10.20506/rst.36.3.2730 Kieffer, F., Wallon, M., 2013. Congenital toxoplasmosis. In:
Dulac O, Lassonde M, Sarnat HB (Eds.). Handbook
of Clinical Neurology. 112, 1099.-1101. http://doi.
org/10.1016/B978-0-444-52910-7.00028-3
McAuley, J.B., 2014. Congenital toxoplasmosis. J Pediatric Infect

Dis Soc. 3, 30-35. http://doi: 10.1093/jpids/piu077
Owen, M.R., Clarkson, M.J., Trees, A.J., 1998. Acute phase toxoplasma abortions in sheep. Vet Rec. 142, 480–482.
Retmanasari, A., Widartono, B.S., Wijayanti, M.A., Artama W.T.,

2017. Prevalence and risk factors for toxoplasmosis in iddle Java, Indonesia. *EcoHealth*. 14, 162–170. https://doi.org/10.1007/s10393-016-1198-5

Robert-Gangneux, F., Dardé, M.L., 2012.Epidemiology of and diagnostic strategies for toxoplasmosis. Clinical Microbiology Reviews. 25, 264–96.

Simanjuntak, T.P., Hatta, M., Tahir, A.M., Sirait, R.H., Karo, M.B., Tambaib, T., Dwiyanti, R., Noviyanti, R.A., Junita, A.R., 2019. Analysis of anti-toxoplasma immunoglobulin G and immunoglobulin M antibody levels after intervention with Curcuma Longa extract on early pregnant mice with acute toxoplasmosis. *J Glob Infect Dis.* 11, 25-29. https://doi.org/10.4103/jgid.jgid_28_18 Subekti, D.T., Kusumaningtyas, E., 2011. Perbandingan uji

serologi toksoplasmosis dengan uji cepat imunostik, ELISA dan aglutinasi lateks. JITV. 16, 224-233.

Thai, T.L., Jun Hojong, Park Seo-Hye, Le Huong Giang, Lee Jinyoung, Ahn Seong Kyu, Kang Jung-Mi, Myint Moe Kyaw, Lin Khin, Sohn Woon- Mok, Nam Ho-Woo, Na Byoung-Kuk, Kim Tong-S00., 2019. Seropravelence of *Toxoplasma gondii* among School Childen in Pyin Oo Lwin and Naung Cho, Upper Myanmar. *Korean J Parasitol.* 57, 303-308. https://doi.org/10.3347/ kjp.2019.57.3.303

Thiébaut, R., Leproust, S., Chene, G., Gilbert, R., 2007. Effectiveness of prenatal treatment for congenital toxoplasmosis: a meta-analysis of individual patients'

data. *Lancet.* 369, 155-122. Yuliawati, I., Nasronudin, N., 2015. Pathogenesis, diagnostic and management of toxoplasmosis. *Indonesian Journal of Tropical and Infectious Disease*. 5, 100–105. https://doi.org/10.20473/ijtid.v5i4.2008
Zhou, Z., Ortiz Lopez, H.A., Pérez, G.E., Burgos, L.M., Farina, J.M. Saldarriaga, G. Lopez, Sapti B. Cotalla H. Pérez, C. Lopez, C. Lope

J.M., Saldarriaga, C., Lopez-Santi, R., Cotella, J.I., Pérez, A.L.S., Baranchuk, A., 2021. 'Toxoplasmosis and the heart. *Curr Probl Cardiol*. 46, 100741. https://doi.org/10.1016/j.cpcardiol.2020.100741