Studi Kasus



Vol. 11, No. 3: 220–227, November 2023

Putative Mechanical Asphyxiation and Cerebral Cyst in a Sudden Death Changeable Hawk Eagle (*Nisaetus chirratus*)

Andreas Bandang Hardian^{1,2}*, Warih Pulung Nugrahani¹, Irhamna Putri Rahmawati¹, Sitarina Widyarini³

¹Wildlife Rescue Centre (WRC) Jogja, Yayasan Konservasi Alam Yogyakarta (YKAY) Jl. Pengasih-Nanggulan, Paingan, Sendangsari, Pengasih, Kulonprogo, D.I.Yogyakarta 55652

²Laboratory of Veterinary Anatomic Pathology, Faculty of Veterinary Medicine, Universitas Brawijaya, Jl. Puncak Dieng, Kunci, Kalisongo, Dau, Malang, Jawa Timur, Indonesia 65151

³Department of Pathology, Faculty of Veterinary Medicine, Universitas Gadjah Mada, Jl. Fauna No. 2, Caturtunggal, Depok,

Karangmalang, Karang Gayam, Caturtunggal, Depok, Sleman, Special Region of Yogyakarta 55281

*Penulis untuk korespondensi : andreasbandangh@ub.ac.id

Diterima 3 April 2023, Disetujui 13 Oktober 2023

ABSTRACT

An adult changeable hawk eagle (*Nisaetus chirratus*) was found dead with no significant lesion. Previous health examination showed no abnormality suggesting that the bird underwent sudden death. Necropsy resulted no significant findings except intact living prey stuck at the upper digestive tract and nodular lesion accompanied with cerebral cyst in the cerebrum. Intact lizard body was found in the proventriculus suggesting that the bird showed odd feeding behaviour of failing to macerate the lizard. Thus, mechanical asphyxiation due to proventricular content compression was highly expected as the cause of this sudden death event. A cerebral cyst with nodular masses was present and might become space-occupying lesion in the cerebrum which distorted the cerebral parenchyma and affected the centre of neural response. Histopathology revealed that there were no proliferative reaction and neoplastic growth present. Hence, we presumed that the nodular masses came from outwards compression during the cyst formation.

Keywords: raptor, eagle, cerebral cyst, mechanical asphyxiation

ABSTRAK

Seekor elang brontok dewasa (*Nisaetus chirratus*) ditemukan mati tanpa adanya lesi signifikan yang teramati pada organ-organ superfisial dan visceral. Pemeriksaan kesehatan sebelumnya menunjukkan tidak adanya abnormalitas yang mengindikasikan bahwa elang mengalami kematian mendadak. Hasil nekropsi menunjukkan adanya lesi nodular disertai dengan kista cerebral pada cerebrum dan ditemukan pakan berupa kadal yang utuh pada saluran digesti bagian atas. Pakan yang masih utuh di sepanjang esofagus dan proventrikulus menunjukkan adanya perilaku makan yang abnormal dan memungkinkan terjadinya asfiksia mekanik akibat adanya kompresi ke trakea dan atau pulmo. Selain itu, terdapat sebuah kista cerebral dengan massa nodular pada cerebrum yang menyebabkan distorsi pada parenkim otak dan kemungkinan mempengaruhi fungsi saraf. Pemeriksaan histopatologi menunjukkan tidak adanya reaksi proliferatif dan pertumbuhan neoplastik. Massa nodular yang terbentuk diduga berasal dari kompresi keluar akibat pembentukan kista. Asfiksia mekanik menjadi dugaan terkuat yang memicu kematian mendadak pada elang ini.

Kata Kunci: raptor, forensik, kista cerebral, asfiksia mekanik

INTRODUCTION

An adult male changeable hawk eagle (*Nisaetus chirratus*) was found dead with the body laid on the cage floor in dorsal recumbency without any external lesion or traumatic injury. This eagle was fed twice with lizard on the day of death; morning feeding around 8.00 am and afternoon feeding at 1.00 pm; and was found dead at 1.25 pm. Information retrieved from animal keepers showed that this eagle was normally preying for the lizards with no suspicious behavioural disorder or gross physical abnormality.

A general health examination was performed on this eagle a day before, including collecting blood sample, physical examination, and morphometry according to a routine procedure. No complication was ever reported in other eagles we previously examined since commencing the annual raptor health check. The heart and respiration rates were 140 and 40 times per minute consecutively. The body temperature was measured at 36.1°C. All organ systems were apparently in normal condition except the pectoral muscle, which was palpated very thin and concave, with body condition score (BCS) 2 out of 5. The body weight was approximately 800 grams. The blood reference interval of changeable hawk eagle is not yet available in Indonesia, thus, we rule out the haematologic finding from our evidence list.

The body was then stored in the freezer about an hour prior to necropsy procedure being held. No additional sample from the cage was taken for further ancillary test. The disease investigation protocol was then performed to seek for the most possible cause and way of death of the deceased eagle.

MATERIALS AND METHODS

The investigation and specimen collection of this deceased eagle have been approved by Ministry of Environment and Forestry of Indonesia through permit number SK.196/KSDAE/SET.3/KSA.3/10/2020 and under ethical clearance document number 022-KEP-UB-2023. The necropsy was immediately conducted following the standard avian necropsy procedure (Garcês & Pires, 2020) two hours after the body was retrieved to prevent the subsequent autolysis and putrefaction. The eagle's head was decapitated and was re-stored to the freezer for the brain extraction next day. We slowly thawed the frozen head in the room temperature for about three hours before conducting the brain extraction. The brain was extracted by chipping the skull following the common method using a bone cutting forceps to expose the calvarium. Once the roof of the skull removed, the head was flipped down and a curved blunt-end scissors was inserted into the bottom of cranial cavity to cut the cranial nerve branches. The extracted brain was then submerged in 10% nonbuffered formalin for next 5-day fixation. We were performing bread-loaf trimming after the brain was thought to completely fixed to see any intracerebral lesion. The prefixed brain and after trimming result are depicted in Figure 2.

The brain specimen was then run for tissue processing and stained using routine Haematoxylin (Harris)-Eosin protocol. Modification was made for clearing period in tissue processing stage with following consecutive regimen: absolute xylene I (10 minutes), absolute xylene II (10 minutes), and absolute xylene III (20 minutes).

RESULTS

Gross Findings

Once we opened the upper digestive tract, the whole body of a lizard given during feeding time was found intact stranded along from oesophagus to the proventriculus. The lizard's head was off, but the large portion of its body seemed likely impacting the stomach orifice. The intestine was filled by ingesta and and another lizard given seemed completely digested. Figure 1 depicts the dissected lower oesophagus and proventriculus containing the intact lizard's body. No significant lesion was discovered except some lesions in the liver and brain. The following sections present the pathological change specifically found in the liver and brain.

There is an approximately 2 mm in diameter, moderately demarcated, yellow, focal, flat, firm, round lesion in the visceral surface of left liver lobe. There are also three, measured < 1 mm in diameter, well demarcated, yellow, multifocal, flat, firm, round pinpoint lesions in the visceral surface of right liver lobe. Moderate yellow discoloration was also encountered in both lobes approximately affecting 30% of liver's surface. The lobes palpation revealed the increase of parenchyma tissue rigidity (hardening) suggesting to hepatic fibrosis or chirrosis or solely postmortem change. Transverse section showed no significant change but moderate blood clot oozing from the parenchyma. The lesions in liver are depicted in Figure 1.

We figured out at least four lesions from this gross brain examination. The most distinctive lesions are an empty cavity resemble a cyst located in the parenchyma of right cerebral lobe and a tumourlike nodule growing up from the right cerebral hemisphere. There are actually two visible cyst-like lesions measured approximately 1 x 3 mm and < 1

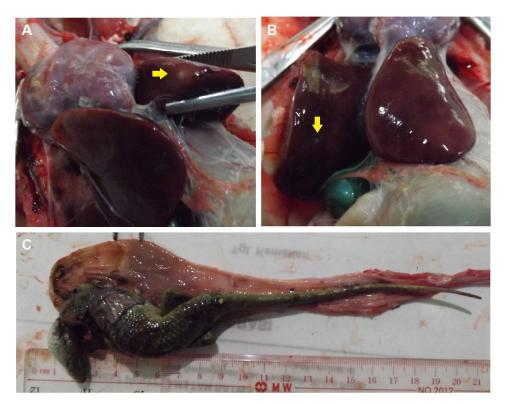

Figure 1. Upper image shows the yellow circular lesions in the visceral surface of liver (figure A and B, yellow arrow). Bottom image (figure C) depicts the intact body of lizard as the content of proventriculus. Putative gross morphological diagnosis: mild multifocal necrotizing hepatitis, mild multifocal hepatic necrosis.

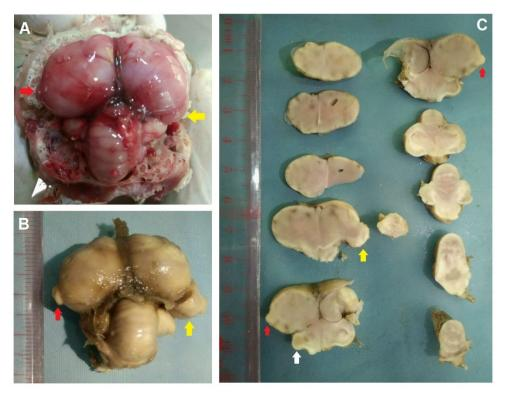

Figure 2. The presence of tumour-like nodules growing up from both cerebral hemisphere (figure A and B, red and yellow arrows), cyst-like empty cavities, and shrinkage of the left optic lobe (figure C, white arrow). Note several brow discolorations in the roof of cerebrum. Putative gross morphological diagnosis: multifocal cerebral tumour, multifocal intracerebral cyst, optic lobe necrosis, multifocal intracerebral haemorrhage.

mm in diameter respectively in the first quadrant of cerebrum and at the top of right cerebral lobe near to the interhemispheric fissure. Unfortunately, the cyst content is possibly washed out.

At least two nodular lesions are encountered in the cerebrum. There is an approximately 2 x 4 x 3 mm, focal, well-demarcated, whitish, irregular, firm nodule rising from left hemisphere of cerebrum. There is also a 5 x 7 x 8 mm, focal well-demarcated, whitish, round, firm nodule bulging out from right hemisphere of cerebrum. The layer demarcation of cerebral parenchyma shows that both inner and outer layer are composing this nodular lesion. The left optic lobe is also reduced in volume with brownish discoloration compared to right optic lobe. There are six, up to 2 mm, randomly distributed, poorly demarcated, multifocal to coalescing brownish discoloration found in the cerebrum. A brownish discoloration was also spotted at the first sight of brain extraction at the anterior surface of left cerebral lobe (Figure 3).

Histopathologic Findings

Histopathologic description reveals significant formation of a cerebral cyst and a dilated vessel whereas no proliferative cell indicating neoplastic feature is present. The density of cell population composing the cerebral parenchyma is relatively even. No clustered hypercellularity observed even in the nodular portion that protrudes from left hemisphere.

The fact that the ingested lizard was still relatively intact led to the assumption that the eagle dead just after swallowing the whole body of a latest lizard given. In addition, it is also a strange behaviour that the eagle did swallow the intact lizard's body instead of tearing it apart first. Since the excessive load of oesophagus may compress the trachea and eventually blocks the airway, mechanical asphyxiation due to tracheal compression is listed in our differential diagnosis list. A putative pathogenesis of this case is established as presented in figure 5.

DISCUSSION

At the moment, it is relatively difficult to track back the health history of eagle with very limited documented health report and data available in the rescue centre. Mechanical asphyxiation might be the highly likely cause of death due to tracheal compression by the overly dilated oesophagealproventricular tube. The similar symptom was also present in case of achalasia (Perez-Colon et al., 2017). Mechanical asphyxiation is described as respiratory motility restriction due to postural manipulation or trauma (Sauvageau & Boghossian, 2010). Two types of mechanical asphyxiation have been proposed to indicate the rationale of this condition: positional and traumatic asphyxiation (Sauvageau & Boghossian, 2010). Considering the presence of potential compression to the trachea and lungs, it is suggested to classify this case as traumatic asphyxiation.

The sudden death of eagle was also ever reported as the result of obesity or fatty liver syndrome which is also commonly reported in poultry due to imbalance nutritional diet (Forbes & Cooper, 1993). Communication with our colleague from a local zoo revealed that the sudden death of eagle is not only happening in our centre. Emaciation marked by very

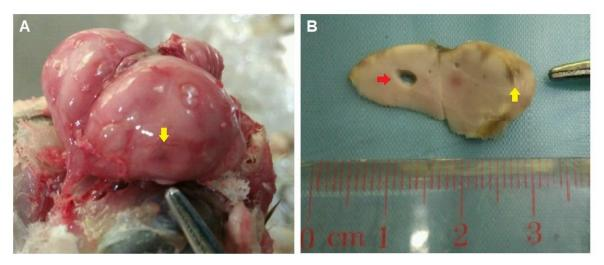

Figure 3. First spotted lesion during brain extraction came up as poorly demarcated, brown, focal, irregular discoloration at the anterior of left hemisphere surface (figure A, yellow arrow). Notice the cavity formed in the right cerebral lobe (figure B, red arrow). Putative gross morphological diagnosis: focal superficial cerebral haemorrhage.

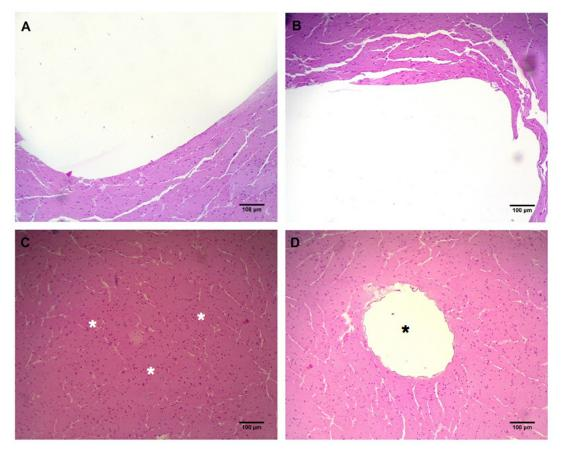

Figure 4. The histopathology of cerebral cyst with routine haematoxylin-eosin staining (figure A and B) shows the empty circumferential space surrounded by cerebral parenchyma. Figure C presents the even density of cell population in grey matter containing neurons (white asterisks) and glial cells. Dilated vessels (black asterisk) are also occasionally observed (figure D). Parenchyma cracks are possibly due to the fixative effect.

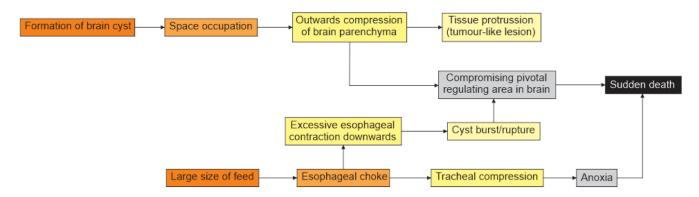

Figure 5. Deduction of case pathogenesis in this deceased changeable hawk eagle emphasizing the potential mechanical asphyxiation and neural damage due to cerebral cyst formation

thin pectoral muscle with low body condition score is commonly encountered in sudden dead eagles previously found in that zoo though the diet has been regularly assessed and it is considerably sufficient to maintain their daily metabolism. It was firstly thought that there may be a problem on the digestive system but no lesion or endoparasite was encountered during our necropsy. *Haemoproteus* infection was also reported causing sudden death in passerine birds (Donovan *et al.*, 2008) and infection in raptors have been reported in several cases with none of clinical sign and lethal case is reported.

The flat yellow pinpoint lesion in liver is very typical to hepatocyte necrosis or early development of focal

causing sudden death in avian species. The key lesion is possibly located in the brain: the tumour-like nodule and former cyst cavity. The tumorous mass always compresses the adjacent tissue and, in the case of brain tumour, it increases the intracranial pressure which alters the vascular permeability and pressure, leading to the local oedema, shape distortion or eventually tissue damage (Bogdanovic et al., 2011). We deduced that, in this case, the cyst size already contributed to deformation and outward protrusion of small portion of right hemisphere, thus also increased intracranial pressure. Cancerous tissue also creates expansive weak vasculature arrangement which is prone to endothelial destruction and eventually haemorrhage (Babu et al., 2016). If the mass is located in the pivotal centre of consciousness or other important organ system regulator in the brain, a sudden movement or impact can impair the cancerous mass integrity causing unexpected neural damage and dysfunction and eventually death. The origin of the cavity is still poorly understood, however, considering the fact that the intracerebral mass may develop oedema, localized interstitial fluid accumulation may initiate a cyst formation in the brain. Other intracerebral cyst ever reported in sudden death case in human are colloid cyst though it is less likely to occur in this case (Babu et al., 2016). Low grade astrocytoma is on our differential diagnosis list due to the low malignancy and relatively low density of cellularity of astrocytes (Kros et al., 2015). It is difficult to estimate the normal density of neuron and glial cells in avian brain; however, to the best of our knowledge, there is no significant difference between cellular density in the protruding mass and in other areas of eagle's cerebrum. Astrocytoma was ever reported in greencheeked conure (Pyrrhura molinae) however the histopathological presentation is way different from our finding (Carleton et al., 2004). Considering that no significant incoordination or neural problem was reported prior to death, we deduced that this cyst formation might not directly affect and contribute to the deceased event of the bird.

Cerebral cyst is rarely reported in birds especially in raptor species. Reflecting the presentation of abnormal fluid-filled-sac formation in pancreas, the histological architecture of our finding is more identic to pseudocyst - while true cyst is always lined by epithelial cells (Parihal & Gulve, 2021). Various cyst categories are present in cutaneous cyst, though the formation might undergo different pathways (Pérez-Muñoz et al., 2019). In bird species, parasite-associatedcyst is identic to Sarcocystis spp., however muscles are more to be prevalent predilection of this parasite. Jakob et al. (1998) also reported the presence of brain cyst in various size due to infestation of Sarcocystis kirmsei in a hill mynah (Gracula religiosa). Bamac et al. (2020) reported sarcocystosis in Brandt's cormorants (Phalacrocorax penicillatus) though only schizonts instead of cyst stage were found in brain parenchyma. Both cases presented various degree of neuronal damage and its manifestation to birds' physiology due to the encephalitis and neuronal necrosis. Massive presumed peripheral brain cyst formation was also ever reported in crested Peking duck (Anas platyrhynchos) located in meninges layer and already triggered neuronal defect (Yaw et al., 2016). In a very occasional case, brain tumour might induce cystic formation as reported in White Leghorn chicken with cerebellar teratoma (Jones, 1964). Toxoplasma gondii is other parasitic protozoa capable inducing brain cyst formation in birds as reported in small passerine and exotic birds (e.g. Carduelis carduelis, Carduelis cannabina, Serinus canaria, Carduelis chloris, Carduelis spinus, Pyrrhula pyrrhula) (Parenti et al., 1986; Garnham et al., 1979).

The presence of sudden death event in wild animal in captive facility like a wildlife rescue and rehabilitation center like ours emphasizes the concern to perform routine examination regularly - regardless of whether there are sick animals – is pivotal to screen the health status of each individuals in the facilities. Wild animals naturally conceal their pain to avoid the predator. Diseased, young, and geriatric animal are prone to be hunted at first place, thus, they tend to hide their pain. Unfortunately, this behaviour is also expressed in their captivity, making keepers and veterinarian unaware to any subtle clinical sign manifested from physiological failure. The sick individuals might exhibit the pain at a latest stage of a disease, leading to an apparent presentation of sudden death or untreatable condition. At this state, intervention is less useful and prognosis is mostly poor which often remains a final choice - euthanasia. Thus, we strongly encourage performing routine health examination as pre-emptive action to prevent a progression of an untreatable illness in captive wild animal. Barrows et al. (2017) suggested eight actions for implementing preventive medicine in zoo including quarantine consisting of pre-departure and post-arrival testing, regular faecal test and deworming, ectoparasite control, 226 | Hardian et al.

vaccination, routine health examination, neonatal and geriatric health test, post mortem investigation, and prophylactic pre-emptive treatment.

significant Based on gross change and histopathologic examination, the most probable cause of death of this eagle was mechanical asphyxiation due to the compression of excessive oesophageal content followed by the formation of cerebral cyst and the presence of cerebral mass adjacent to aforementioned cyst. We deduce that this nodular mass might rise due to the outward compression of cyst formation and space occupation. Sudden movement or traumatic contusion in the calvarium might damage the cyst and impair the adjacent neurons leading to neural damage.

ACKNOWLEGMENTS

We acknowledged The Ministry of Environment and Forestry - Republic of Indonesia and Yogyakarta Nature Resource and Conservation Centre for their assistance and permission for this disease investigation.

"All authors declare that there are no conflicts of interest".

REFERRENCES

- Abdullah M, Zankana E, Ameen V. 2014. Pathological changes in turkeys liver associated with Histomoniasis in Duhok City, Kurdistan Region, Iraq. Iraqi Journal of Veterinary Sciences 28: 55-59.
- Babu R., Rai S, Bakkannavar S, Shetty Ph. 2016. Meningioma-a Cause of Sudden Death. International Journal of Medical Toxicology and Forensic Medicine 6: 47-9.
- Bamac OE, Rogers KH, Arranz-Solís D, Saeij JP, Lewis S, Duerr R, Skoglund J, Peronne, Mete A. 2020. Protozoal encephalitis associated with Sarcocystis calchasi and S. falcatula during an epizootic involving Brandt's cormorants (*Phalacrocorax penicillatus*) in coastal Southern California, USA. International Journal for Parasitology: Parasites and Wildlife 12: 185-191.
- Barrows M, Killick R, Saunders R, Tahas S, Day C, Wyatt K, Horspool T, Lackey LB, Cook J. 2017. Retrospective analysis of elective health examinations as preventative medicine interventions at a zoological collection. *Journal of Zoo and Aquarium Research* 5: 25-32.
- Bogdanovic L, Savic S, Basta-Jovanovic G, Radojevic-Skodric S, Bogdanovic J. 2011. Death caused by undiagnosed primary intracranial neoplasmas-an

autopsy study. Romanian Journal of Legal Medicine 19: 107-10.

- Brown DL, Van Wettere AJ, Cullen JM. 2016. Hepatobiliary System and Exocrine Pancreas. In Zachary JF (Ed.). Pathologic Basis Of Veterinary Disease, Sixth Edition. *Elsevier Health Sciences*. *Missouri*. p412-470.
- Carleton RE, Garner MM, Nayden D. 2004. Malignant astrocytoma with characteristics of a glioblastoma multiforme in a green-cheeked conure (*Pyrrhura molinae*). Journal of Avian Medicine and Surgery 18: 106-110.
- Donovan TA, Schrenzel M, Tucker TA, Pessier AP, Stalis IH. 2008. Hepatic hemorrhage, hemocoelom, and sudden death due to Haemoproteus infection in passerine birds: eleven cases. *Journal of Veterinary Diagnostic Investigation* 20: 304-313.
- Dutta P, Borah M, Gangil R, Singathia R. 2015. Gross/ Histopathological impact of Salmonella Gallinarum isolated from layer chickens in Jaipur and their antibiogram assay. International Journal of Advanced Veterinary Science and Technology 4: 153-159.
- Forbes NA, Cooper JE. 1993. Fatty liver-kidney syndrome of merlins. In Redig PT (Ed.) Raptor Biomedicine. U of Minnesota Press. Minnesota p45-48.
- Garcês A, Pires I. 2020. Necropsy Techniques for Examining Wildlife Samples. Bentham Science Publishers. Singapore. p39-66.
- Garnham PCC, Duggan AJ, Sinden RE. 1979. A new species of Sarcocystis in the brain of two exotic birds. Annales de Parasitologie Humaine et Comparée 54: 393-400.
- Ghaly S, Awadin W, Elsawak A. 2017. Pathological and Immunohistochemical Study of P. multocida Capsular Type A in Tissues of Chickens and Ducks Infected with Fowl Cholera. Assiut Veterinary Medical Journal 63: 1-18.
- Jakob W, Stolte M, Odening K, Bockhardt I. 1998. Sarcocystis kirmsei in the brain of a hill mynah (Gracula religiosa). Journal of Comparative Pathology 118: 75-80.
- Jones LD. 1964. Avian cerebellar teratoma. Avian Diseases 8: 580-584.
- Kros JM, Mustafa DM, Dekker LJ, Sillevis Smitt PA, Luider TM, Zheng PP. 2015. Circulating glioma biomarkers. *Neuro-oncology* 17: 343-360.
- Parenti E, Sola SC, Turilli C, Corazzola S. 1986. Spontaneous toxoplasmosis in canaries (*Serinus canaria*) and other small passerine cage birds. *Avian Pathology* 15: 183-197.
- Parenti E, Sola SC, Turilli C, Corazzola S. 1986. Spontaneous toxoplasmosis in canaries (Serinus

canaria) and other small passerine cage birds. Avian Pathology 15: 183-197.

Parihar PH, Gulve SS. 2021. Mediastinal Extension of Pancreatic Pseudocyst--A Case Report. Journal of Evolution of Medical and Dental Sciences 10: 316-319.

- Perez-Colon A, Lan G, Paik I. 2017. A Case of Achalasia Causing Tracheal Compression and Respiratory Compromise: 1721. Official journal of the American College of Gastroenterology ACG: 112: 1720-1721.
- Pérez-Muñoz N, Llamas-Velasco M, Castillo-Capponi G, Morgado-Carrasco D, Iglesias-Sancho M, Carrasco-García MÁ, Fernández-Figueras MT. 2019.

Dermatopathology of cutaneous cystic lesions: a practical review with diagnostic clues and pitfalls. *The American Journal of Dermatopathology* 41: 783-793.

- Sauvageau A, Boghossian E. 2010. Classification of asphyxia: the need for standardization. *Journal of Forensic sciences* 55: 1259-1267.
- Yaw TJ, Cain B, Fales-Williams A, Jeffrey ND. 2016. Removal of a Presumed Peripheral Cerebral Cyst via Craniectomy in a Crested Pekin Duck (Anas platyrhynchos f dom). Journal of Avian Medicine and Surgery 30: 263-268.